Emphysematous gastritis in a patient with an acute gastrointestinal bleed

Cristina Morataya MD, MPH, Kendall Creed MD, Gaspar Del Rio-Pertuz MD, Annia Cavazos MD, Eman Attaya MD

CASE

A 50-year-old man was admitted for scheduled left tibia internal fixation procedure after a motorcycle accident. He has a past medical history significant for obesity, hypertension, COPD, hepatitis C, colorectal cancer status post colectomy, CHF status post single chamber ICD placement, 32 pack-year history of smoking, and prior methamphetamine and cocaine abuse. During his first postoperative night, patient had acute epigastric pain associated with coffee-ground emesis and melena. He denied any recent consumption of alcohol, NSAID use, or prior episodes of melena. He was transferred to ICU for acute GI bleeding. On presentation, patient was diaphoretic with HR of 107 beats/min, RR of 22 breaths/min, and BP of 92/57 mmHg. Laboratory tests showed WBC of 13.99 K/µL and Hb of 12.8 g/dL. Blood cultures were negative. Endoscopy performed the next day revealed nonbleeding ulcerative distal esophagitis and a large necrotic ulcer occupying half of the proximal gastric body. Subsequent abdominal computed tomography scan showed emphysematous gastritis of the fundus and proximal body with perigastric fat stranding and no free air (Figure 1). Abdominal x rays and physical examination were negative for signs of peritonitis or perforation (Figure 2). Therefore, patient's condition was managed conservatively with broad spectrum IV antibiotics (clindamycin, meropenem, vancomycin, and micafungin), proton pump inhibitors (PPI), and fluid resuscitation. He was discharged home on oral PPIs 6 days after hospitalization.

Corresponding author: Cristina Morataya Contact Information: Ana.morataya@ttuhsc.edu DOI: 10.12746/swrccc.v9i40.885

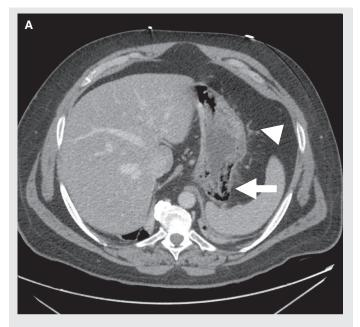

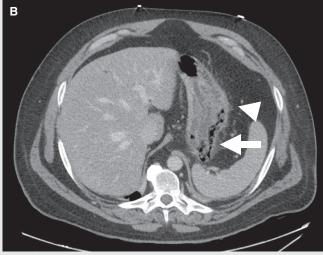

Figure 1A and B. Axial computed tomographic images of the abdomen and pelvis with contrast show intramural gas in the gastric fundus and greater curvature (arrow) consistent with emphysematous gastritis. Pointer showing mild perigastric inflammatory fat stranding.

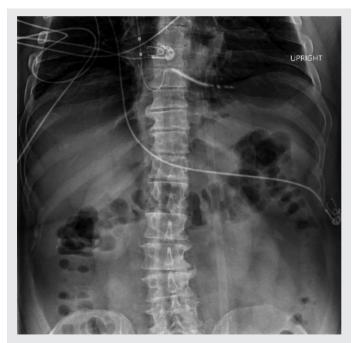

Figure 2. Abdominal x-ray with no signs of intestinal perforation or free intraperitoneal air.

DISCUSSION

Emphysematous gastritis (EG) is a rare form of gastritis characterized by presence of gas in the gastric wall. 2 Up to June 2014, there has been 59 EG adult cases reported in literature. 6 Emphysematous gastritis is more commonly caused by gas producing organisms, including Streptococcus, Clostridium and Enterobacter species, Escherichia coli, Staphylococcus aureus, Klebsiella pneumonia, Pseudomonas aeruginosa, and Candida species. 1 Risk factors include any disruption of the gastric mucosal barrier, including prior abdominal surgery, caustic ingestion, use of NSAIDS, alcohol abuse, immunosuppressive status (diabetes, renal failure), and long-term steroid use.² Emphysematous gastritis is a potentially fatal disease that carries a mortality rate of 55-61% with systemic toxicity with or without hematemesis and melena as common presentation.5 Computed tomography is the gold standard for diagnosis with demonstration of intramural gas in the stomach.3 Management involves bowel rest, PPIs, IV fluid resuscitation and broad-spectrum antibiotics.4 Surgery is recommended in cases of clinical

deterioration in patients who fail conservative therapy or present with peritonitis.⁵

This case of emphysematous gastritis in a middle-aged male had no clear incident event. Gastric vaso-constriction from methamphetamine abuse possibly caused gastric ischemia with secondary infection and gas invasion. Patient also had a colostomy seven months prior and a history of CHF which could contribute to decreased blood flow. No organism was identified; however, no organisms are identified in up to 42.5% of cases.⁴ Non-operative treatment has demonstrated lower mortality rate compared with surgical intervention.⁶

Keywords: emphysematous gastritis, gastric perforation, peritonitis, GI bleed

Article citation: Morataya C, Creed K, Del Rio-Pertuz G, Cavazos A, Attaya E. Emphysematous gastritis in a patient with an acute gastrointestinal bleed. The Southwest Respiratory and Critical Care Chronicles 2021;9(40):79–81

From: Department of Internal Medicine (CM, KC, GRP, AC), Texas Tech University Health Sciences Center, Lubbock, Texas; Department of Radiology (EA), University Medical Center, Lubbock, Texas

Submitted: 6/21/2021 **Accepted:** 7/2/2021

Reviewer: Mohamed Attaya MD Conflicts of interest: none

This work is licensed under a Creative Commons Attribution-ShareAlike 4.0 International License.

REFERENCES

- 1. Moosvi AR, Saravolatz LD, Wong DH, et al. Emphysematous gastritis: case report and review. Reviews of Infectious Diseases 1990;12(5):848–855. https://doi.org/10.1093/clinids/12.5.848.
- 2. Al-Jundi W, Shebl A. Emphysematous gastritis: case report and literature review. Int J Surg 2008 Dec;6(6):e63–6. doi: 10.1016/j.ijsu.2007.02.007.
- **3.** Matsushima K, Won EJ, Tangel MR, et al. Emphysematous gastritis and gastric emphysema: similar radiographic findings, distinct clinical entities. World J Surg 2015;39:1008–1017. https://doi.org/10.1007/s00268-014-2882-7

- **4.** Nasser H, Ivanics T, Leonard-Murali S, et al. Emphysematous gastritis: A case series of three patients managed conservatively. Int J Surg Case Rep 2019;64:80–84. doi: 10.1016/j.ijscr.2019. 09.046.
- **5.** Riaz S, Kudaravalli P, Saleem SA, et al. Emphysematous gastritis: a real indication for emergent surgical intervention?
- Cureus. 2020 May 13;12(5): e8106. doi: 10.7759/cureus. 8106.
- **6.** Watson A, Bul V, Staudacher J, et al. The predictors of mortality and secular changes in management strategies in emphysematous gastritis. Clin Res Hepatol Gastroenterol. 2017 Feb; 41(1):e1–e7. doi: 10.1016/j.clinre.2016.02.011.